CBCT in the evaluation of airway — minimizing orthodontic relapse

Dr. Steven Olmos discusses the four points of breathing obstruction

or those of us who treat obstructive sleep apnea (OSA) or those who have tried but run into problems that make you want to throw up your hands, think about the four points of breathing obstruction. Each patient has a different set of obstructions, so decisions on how to choose between the hundreds of appliances to treat breathing disorders are based upon multiple points of obstruction. The best treatment may be combination therapy (hybrid): oral appliance therapy, nasal positive pressure, and nasal surgery. The optimal result is one in which the four points of obstruction are best managed. Triage of options is dependent on a good clinical exam of the tongue and its posture and cone beam computed tomography (CBCT).

So much of the literature and techniques to treat OSA for oral appliance therapy centers on moving the mandible forward for

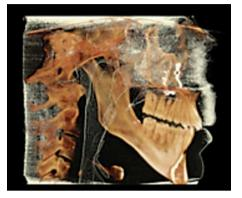

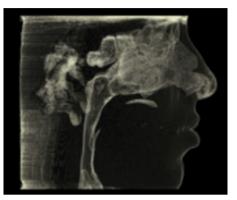

Educational aims and objectives

This article aims to discuss the four points of breathing obstruction.

Expected outcomes

Orthodontic Practice US subscribers can answer the CE questions on page 45 to earn 2 hours of CE from reading this article. Correctly answering the questions will demonstrate the reader can:

- Identify the four points of breathing obstruction.
- Realize various techniques to treat OSA for oral appliance therapy.
- Recognize that CBCT may be an effective imaging modality for viewing OSA-related anatomy
- See how nasal obstruction influences OSA
- Realize that failure to evaluate all four points of obstruction and failure to establish a patent airway will
 affect the longevity of any dental treatment being rendered.

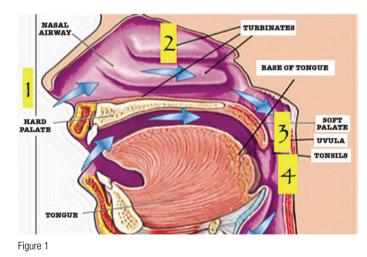

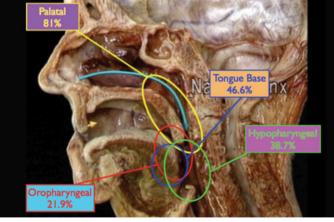



Steven Olmos, DDS, DABCP, DABCDSM, DABDSM, DAAPM, FAAOP, FAACP, FICCMO, FADI, FIAO, has been in private practice for more than 30 years with the last 20 years devoted to research and treatment of craniofacial pain, temporomandibular disorder (TMD), and sleep-disordered breathing. He obtained his DDS from the University of Southern California School of Dentistry and has continued his postgraduate education with over 4,000 hours and board certifications in the fields of mandibular orthopedic dysfunction and sleep-disordered breathing. Dr. Olmos is the founder of TMJ & Sleep Therapy Centres International with 28 licensed Centres in 5 countries dedicated exclusively to the diagnosis and treatment of these disorders. His protocols are an assimilation of his knowledge base, which is reflected by certifications in all philosophies of treatment both medical and dental. Dr. Olmos is an adjunct professor at the University of Tennessee School of Dentistry, where his system of diagnosis and treatment are utilized at the school's Craniofacial Pain Center. This effort is focused to establish protocols between dentistry and medicine for optimal treatment outcomes.

the beneficial effect of increasing the velopharynx and genioglossus tension to open the oropharynx. There is no one mandibular advancement device design that works for all patients with OSA.¹ The percentages of the frequency of these obstructions² are shown in Figure 2.

A patient whose tongue retracts on opening will have limited success with an oral

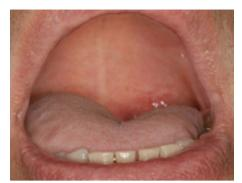

Figure 3: Tongue retracting on opening

appliance that does not address this condition. Tongue pillows designed to move the tongue forward are indicated, as mandibular forward titration alone will not address this condition. Scalloping of the tongue is 70% predictive of OSA as shown in Figure 3.

Normal breathing is through the nose. Air drawn through the nose is filtered, moistened, heated, and combined with nitric oxide (a gas concentrated primarily in the maxillary sinuses that has antibiotic and antifungal properties). Proper nasal breathing helps prevent upper respiratory infections.⁴

Literature demonstrates that the two biggest factors in success with oral appliance therapy for OSA are body mass index (BMI) and nasal airway resistance.⁵ Diet and exercise are most often addressed, but the second biggest factor is often overlooked.

Nasal obstruction can be as simple as narrow or collapsed nares. The Clinical consensus statement, published in the *Journal of Otolaryngology-Head and Neck Surgery* in 2010, established Nasal Valve Collapse as a diagnosable condition with specific treatment options for it.⁶ Obstructions of the flow of air through the internal nose can be as simple as soft tissue hypertrophy from food sensitivity or allergies. This is because the nasal structures are lined with erectile tissue and, therefore, are directly sensitized by irritants.⁷

Nasal obstruction can be due to underdevelopment of the skeletal structures or excessive development such as conchae bullosa, which can compress the uncinate process thus blocking maxillary sinus drainage (Figure 5). Nasal obstruction contributes to OSA and needs proper diagnosis for appropriate surgery.⁸

Lymphatic tissue obstruction such as adenoids and tonsils is a major airway obstruction in children and adults. A study published in the October 2014 edition of the American Journal of Orthodontics and Dentofacial Orthopedics (AJO-DO) demonstrated that CBCT was as accurate

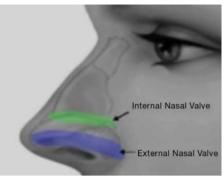



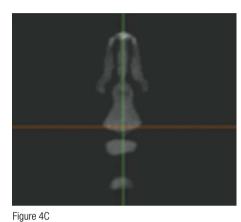

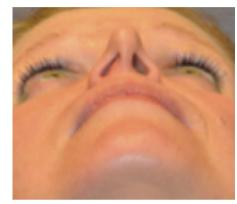

Nasal Valve Region

Internal Nasal Valve (Cross-section view)

Lateral Nasal Wall

Inferior Turbinate

Septum

Figure 4B

Figure 4D

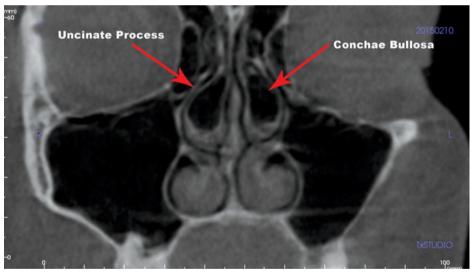

Figure 5

Figure 6

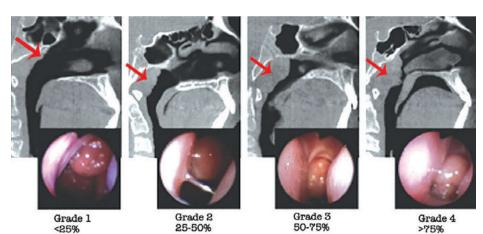

Volume 6 Number 2

CONTINUING EDUCATION

as nasoendoscopy for adenoid and tonsil $\ensuremath{\mathsf{evaluation.}}\xspace^9$

CBCT has the answers to identifying these problems and when we, as dentists, need to work with other specialists for optimal treatment success. The American Dental Association (ADA) recently published a recommendation that when CBCT is utilized, that the entire head be imaged to prevent missing incidental findings.¹⁰ The most frequent incidental findings are nasal and sinus related. This is extremely important as CBCT is used for TMD, implant, and orthodontic therapy without review of breathing disorders that likely affect the therapy and can be the origin. The Orofacial Pain Prospective Evaluation and Risk Assessment (OPPERA) study (NIH funded)

compared two large groups of TMD and OSA patients and determined that OSA symptoms preceded first-onset TMD.¹¹ Research in addition to Dr. Harvold demonstrated in the orthodontic literature 30 years ago that blocking nasal breathing results in open bite as the tongue pushes forward to

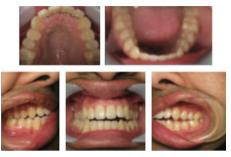

Figure 7

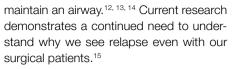

This is demonstrated in Figures 7-11 below in a 19-year-old male post-orthodontic therapy with retention.

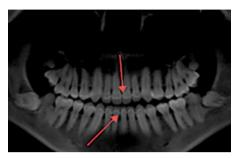

Figure 8

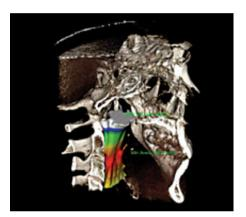

Figure 9: Narrow oro-pharyngeal airway

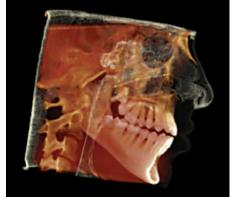

Figure 10: Tx STUDIO™ (i-CAT, Imaging Sciences International) software allows for quantifying nasal volume

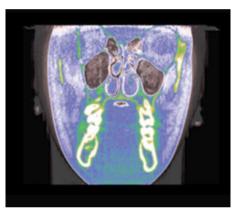

Figure 11: Total nasal obstruction soft tissue hypertrophy of middle and inferior turbinates

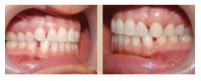

Figure 12: Diastemas developed as the tongue pushed the retained anteriors

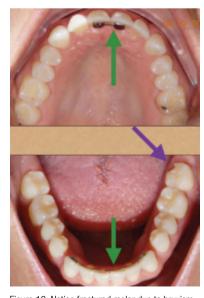

Figure 13: Notice fractured molar due to bruxism

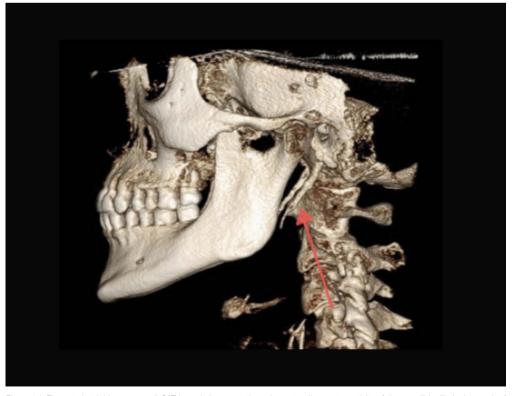

Figure 14: Elongated styloid processes (i-CAT image) demonstrating a long-standing motor activity of the mandible, likely the result of maintaining a patent airway^{16,17,18}

This also explains diastemas that develop as we age with the development of OSA as demonstrated with a 45-year-old female with mild OSA (AHI 7.4), 20 years post-ortho with retention (Figures 12-14).

Implant failures may be related to the patient having bruxism secondary to OSA. Nightguards are frequently produced after implant restoration. Recent research has shown that if the patient has OSA, night-guards can worsen the suffocating events by 50%.^{19,20} The latest research demonstrates the relationship between OSA and periodontal disease (PD).^{21,22,23} Mouth breathing resulting in dry mouth increases the risk of caries and periodontal plaque.^{24,25}

Every aspect of dentistry is affected by a blocked airway. Dental and medical problems overlap so frequently and manifest as symptoms in the head and neck. It is imperative to evaluate breathing from the tip of the nose to the epiglottis. Failure to evaluate all four points of obstruction and failure to establish a patent airway will affect the longevity of any dental treatment being rendered. Whether the treatment is orthodontic, prosthodontic, periodontal, or in the treatment and management of OSA, the use of CBCT imaging is a necessity.

REFERENCES

1. Ahrens A, McGrath C, Hägg U. A systematic review of

the efficacy of oral appliance design in the management of obstructive sleep apnoea. *Eur J Orthod.* 2011;33(3):318-324.

- Vroegop AV, Vanderveken OM, Boudewyns AN, Scholman J, Saldien V, Wouters K, Braem MJ, Van de Heyning PH, Hamans E. Drug-induced sleep endoscopy in sleep-disordered breathing: report on 1249 cases. *Laryngoscope*. 2014;124(3):797-802.
- Weiss TM, Atanasov S, Calhoun KH. The association of tongue scalloping with obstructive sleep apnea and related sleep pathology. *Otolaryngol Head Neck Surg.* 2005;133(6):966-971.
- Gupta N, Goel N, Kumar R. Correlation of exhaled nitric oxide, nasal nitric oxide and atopic status: A crosssectional study in bronchial asthma and allergic rhinitis. *Lung India*. 2014;31(4):342-347.
- Zeng B, Ng AT, Qian J, Petocz P, Darendeliler MA, Cistulli PA. Influence of nasal resistance on oral appliance treatment outcome in obstructive sleep apnea. *Sleep.* 2008;31(4):543-547.
- Rhee JS, Weaver EM, Park SS, Baker SR, Hilger PA, Kriet JD, Murakami C, Senior BA, Rosenfeld RM, DiVittorio D. Clinical consensus statement: Diagnosis and management of nasal valve compromise. *Otolaryngol Head Neck Surg.* 2010;143(1):48-59.
- Eccles R. Sympathetic control of nasal erectile tissue. Eur J Respir Dis Suppl. 1983;128 (Pt 1):150-4.
- Michels DS, Rodrigues AM, Nakanishi M, Sampaio AL, Venosa AR. Nasal involvement in obstructive sleep apnea syndrome. Int J Otolaryngol. 2014. 2014;717419. doi: 10.1155/2014/717419. Epub 2014 Nov 20.
- Major MP, Witmans M, El-Hakim H, Major PW. Flores-Mir C. Agreement between cone-beam computed tomography and nasoendoscopy evaluations of adenoid hypertrophy. *Am J Orthod Dentofacial Orthop*. 2014:146(4):451-459.
- Edwards R, Altalibi M, Flores-Mir C. The frequency and nature of incidental findings in cone-beam computed tomographic scans of the head and neck region: a systematic review. J Am Dent Assoc. 2013;144(2):161-170.
- Sanders AE, Essick GK, Fillingim R, Knott C, Ohrbach R, Greenspan JD, Diatchenko L, Maixner W, Dubner R, Bair E, Miller VE, Slade GD. Sleep apnea symptoms and risk of temporomandibular disorder: OPPERA cohort. J Dent Res. 2013;92(7 suppl):70S-7S.
- Harvold E, Tomer BS, Vargervik K, Chierici G. Primate experiments on oral respiration. Am J Orthod. 1981;79(4):359-372.
- 13. Vargervik K, Miller AJ, ChiericiG, Harvold E, Tomer BS.

Morphologic response to changes in neuromuscular patterns experimentally induced by altered modes of respiration. *Am J Orthod.* 1984;85(2):115-124.

- Miller AJ, Vargervik K, Chierici G. Experimentally induced neuromuscular changes during and after nasal airway obstruction. Am J Orthod. 1984;85(5):385-392.
- Porciúncula GM, Koerich L, Eidson L, Gandini Junior LG, Gonçalves JR. Can cone-beam computed tomography superimposition help orthodontists better understand relapse in surgical patients? *Am J Orthod Dentofacial Orthop.* 2014;146(5):641-654.
- Schames SE, Schames J, Schames M, Chagall-Gungur SS. Sleep bruxism, an autonomic self-regulating response by triggering the triggeminal cardiac reflex. *J Calif Dent Assoc.* 2012;40(8):670-671, 674-676.
- Simmons JH. Neurology of sleep and sleep-related breathing disorders and their relationships to sleep bruxism. J Calif Dent Assoc. 2012;40(2):159-167.
- Ohayon MM, Li KK, Guilleminault C. Risk factors for sleep bruxism in the general population. *Chest.* 2001;119(1):53-61.
- Gagnon Y, Mayer P, Morisson F, Rompré PH, Lavigne GJ. Aggravation of respiratory disturbances by the use of an occlusal splint in apneic patients: a pilot study. *Int J Prosthodont*. 2004;17(4):447-453.
- Nikolopoulou M, Ahlberg J, Visscher CM, Hamburger HL, Naeije M, Lobbezoo F. Effects of occlusal stabilization splints on obstructive sleep apnea: a randomized controlled trial. J Orofac Pain. 2013;27(3):199-205.
- Gunaratnam K, Taylor B, Curtis B, Cistulli P. Obstructive sleep apnoea and periodontitis: a novel association? *Sleep Breath.* 2009;13(3):233-239.
- Nizam N, Basoglu OK, Tasbakan MS, Nalbantsoy A, Buduneli N. Salivary Cytokines and the Association Between Obstructive Sleep Apnea Syndrome and Periodontal Disease. *J Periodontol.* 2014;85(7):e251-e258.
- Seo WH, Cho ER, Thomas RJ, An SY, Ryu JJ, Kim H, Shin C. The association between periodontitis and obstructive sleep apnea: a preliminary study. *J Periodontal Res.* 2013;48(4):500-506.
- Bakor SF, Pereira JC, Frascino S, Ladalardo TC, Pignatari SS, Weckx LL. Demineralization of teeth in mouth-breathing patients undergoing maxillary expansion. *Braz J Otorhinolaryngol.* 2010;76(6):709-712.
- Ashley FP, Usiskin LA, Wilson RF, Wagaiyu E. The relationship between irregularity of the incisor teeth, plaque, and gingivitis: a study in a group of schoolchildren aged 11-14 years. *Eur J Orthod.* 1998;20(1):65-72.

Did you know... You can take all of the CE quizzes online?

